

Submit a Manuscript: http://www.wjgnet.com/esps/ Help Desk: http://www.wjgnet.com/esps/helpdesk.aspx DOI: 10.4330/wjc.v8.i6.362 World J Cardiol 2016 June 26; 8(6): 362-367 ISSN 1949-8462 (online) © 2016 Baishideng Publishing Group Inc. All rights reserved.

MINIREVIEWS

Thrombosis in ST-elevation myocardial infarction: Insights from thrombi retrieved by aspiration thrombectomy

Daniel Rios P Ribeiro, Eduardo Cambruzzi, Marcia Moura Schmidt, Alexandre S Quadros

Daniel Rios P Ribeiro, Eduardo Cambruzzi, Marcia Moura Schmidt, Alexandre S Quadros, Instituto de Cardiologia/ Fundação Universitária de Cardiologia (IC/FUC), Porto Alegre 90620-001, Brazil

Author contributions: All of the authors contributed to this paper.

Conflict-of-interest statement: There are no conflicts of interests to disclose.

Open-Access: This article is an open-access article which was selected by an in-house editor and fully peer-reviewed by external reviewers. It is distributed in accordance with the Creative Commons Attribution Non Commercial (CC BY-NC 4.0) license, which permits others to distribute, remix, adapt, build upon this work non-commercially, and license their derivative works on different terms, provided the original work is properly cited and the use is non-commercial. See: http://creativecommons.org/ licenses/by-nc/4.0/

Correspondence to: Alexandre S Quadros, MD, PhD, Instituto de Cardiologia/Fundação Universitária de Cardiologia (IC/FUC), Av. Princesa Isabel, 395, Santana, Porto Alegre 90620-001, Brazil. quadros.pesquisa@gmail.com Telephone: +55-51-32303600 Fax: +55-51-32172035

Received: June 28, 2015 Peer-review started: July 5, 2015 First decision: August 16, 2015 Revised: March 15, 2016 Accepted: April 7, 2016 Article in press: April 11, 2016 Published online: June 26, 2016

Abstract

In patients with ST-elevation myocardial infarction, recurrent cardiovascular events still remain the main cause of morbidity and mortality, despite significant improvements in antithrombotic therapy. We sought to review data regarding coronary thrombus analysis provided by studies using manual aspiration thrombectomy (AT), and to discuss how insights from this line of investigation could further improve management of acute coronary disease. Several studies investigated the fresh specimens retrieved by AT using techniques such as traditional morphological evaluation, optical microscopy, scanning electron microscopy, magnetic resonance imaging, and immunohistochemistry. These approaches have provided a better understanding of the composition and dynamics of the human coronary thrombosis process, as well as its relationship with some clinical outcomes. Recent data signaling to new antithrombotic therapeutic targets are still emerging.

Key words: Myocardial infarct; Aspiration; Mechanical; Thrombectomy; Thrombus; Immunohistocytochemistry

© **The Author(s) 2016.** Published by Baishideng Publishing Group Inc. All rights reserved.

Core tip: This paper describes the importance of coronary thrombosis as a direct effector of ST-elevation acute myocardial infarction, reviewing important data provided by coronary aspiration thrombectomy regarding thrombus composition and its relationship with clinical variables. The knowledge of such data is an important basis for improving antithrombotic therapy, as it signals for potential new therapeutic targets.

Ribeiro DRP, Cambruzzi E, Schmidt MM, Quadros AS. Thrombosis in ST-elevation myocardial infarction: Insights from thrombi retrieved by aspiration thrombectomy. *World J Cardiol* 2016; 8(6): 362-367 Available from: URL: http://www. wjgnet.com/1949-8462/full/v8/i6/362.htm DOI: http://dx.doi. org/10.4330/wjc.v8.i6.362

INTRODUCTION

Over the past years, improvements in antithrombotic and reperfusion therapies have been associated with



decreasing mortality in the setting of ST-elevation acute myocardial infarction (STEMI)^[1]. However, coronary artery disease (CAD) remains the leading cause of death worldwide^[2], so that efforts are still needed in order to better treat this condition. In most cases, STEMI is caused by the disruption of vulnerable atherosclerotic plaques associated with intense inflammatory activity of a dysfunctional endothelium. Such rupture is the trigger for platelet activation and aggregation and thrombin formation, culminating with total occlusion of the coronary artery by thrombus^[3].

Because of the pivotal role of thrombus as a final effector of coronary occlusion and ischemic injury in most cases of acute coronary syndromes, many efforts have been made to improve antithrombotic therapy. For example, antithrombotic drugs like prasugrel and ticagrelor, as compared to clopidogrel, have shown to reduce ischemic events and even mortality in STEMI patients^[4,5]. Recently, a large clinical trial demonstrated that double antiplatelet therapy with ASA and ticagrelor significantly reduced the risk of cardiovascular death, myocardial infarction (MI), or stroke in patients with previous MI^[6].

Despite of these significant improvements in the medical treatment of patients with CAD, recurrent cardiovascular events still remain the main cause of morbidity and mortality, which justifies further studies to better understand the physiopathology of human coronary thrombosis.

ASPIRATION THROMBECTOMY

Percutaneous coronary intervention (PCI) has been shown to be the preferred method of reperfusion in patients with ST-elevation acute MI^[7]. The high thrombotic burden and the subsequent compromise of coronary flow after dilatation and stent implantation in many cases stimulated the development of adjunctive devices designed to remove thrombi. The manual aspiration thrombectomy (AT) technique was the most successful of such approaches, and it has gained widespread use after the demonstration of improved angiographic results and clinical outcomes in the TAPAS trial^[8]. On the other hand, enthusiasm over this technique has substantially waned after recent reports of lack of benefit in the large TASTE and TOTAL trials^[9-11].

The demonstration of lack of clinical benefit of AT in these trials is not fully understood yet. One possible explanation is that manual thrombectomy was not effective enough, which is supported by a recent TOTAL substudy using optical coherence tomography^[12]. In this analysis, there was no difference between the two groups of patients randomized (routine upfront manual thrombectomy *vs* PCI alone) with respect to the mean amount of thrombus, although this residual amount was relatively low on average. Another substudy, evaluating angiographic variables, found a 30% reduction in the distal embolization in favor of the thrombectomy group,

being this surrogate endpoint an independent predictor of mortality^[13]. Assuming that for every 10 patients who have distal embolization, maybe one or two will die related to that, we would expect a reduction of mortality in the range of 10% or 15%, a difference which no trial was powered to detect.

Regardless of the clinical appropriateness of AT in current practice, its development has made possible a new line of investigation, with the opportunity of analyzing fresh specimens of in vivo coronary thrombi, assessing morphology, histology, immunohistochemistry and others^[14,15]. Before the availability of this procedure, studies of coronary thrombi were performed mainly by post-mortem analyzes, angioscopy or exvivo analysis^[16-20]. The information derived from postmortem studies is reliable, but it is always limited by the selection bias that occur when studying only patients who died. Angioscopy provides in vivo information of thrombi morphology and color, but it has been used rarely due to technical difficulties of the method. Experimental studies, like the Badimon chamber^[21] and others, are limited by not evaluating the process of human coronary thrombosis in vivo.

On the other hand, AT is limited by the relative frequent occurrence of unsuccessful procedures, which have been reported in approximately 25% of the patients^[8]. Potential causes for failing to retrieve thrombotic material are partial lyses of thrombi by pharmacological therapy administered before arrival in the catheterization laboratory, non-thrombotic lesions, distal embolization before aspiration and limitations of the current aspiration devices. Challenging anatomies for performing AT include tortuous and/or calcified vessels, bifurcations, very distal lesions and small vessels^[22].

Morphology of coronary thrombi

Thrombus varies widely in shape and size. Arterial thrombi usually are about one centimeter long, arising at the site of an endothelial injury (for example, an atherosclerotic ruptured plaque) in the retrograde direction from the point of anchorage. It generally consists of a tangled network of variable amounts of platelets, fibrin, erythrocytes and degenerate leukocytes^[23].

In patients with acute coronary syndromes, there are several factors associated with thrombus size, such as the intensity of anticoagulant and antithrombotic therapy^[24,25], the age of the thrombus^[14,26], and the presence of flow in the infarct-related artery before primary PCI^[18]. Thrombus burden is an established predictor of complications during PCI with or without stents^[27,28].

Another condition that may influence the characteristics of coronary thrombi is the presence of diabetes mellitus (DM). In this setting, thrombus area seems to be greater^[21] and coronary plaques present greater total and distal plaque load than in those subjects without DM^[16]. Moreno *et al*^[29], evaluating coronary tissue retrieved by atherectomy, found a large content of lipidrich atheroma, macrophage infiltration and subsequent

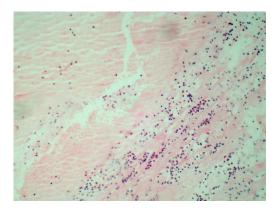

Figure 1 Recent coronary thrombus composed of fibrin, white blood cells and red blood cells, hematoxylin-eosin, 200 \times .

thrombosis in patients with DM.

According to the macroscopic appearance, thrombi can be classified as white, red or mixed. White thrombi are mainly composed of platelets and fibrin^[30]. Mizuno and cols showed that white thrombi occur when blood flow was not completely interrupted in the vessel^[18]. In patients with STEMI, we have previously demonstrated that white thrombus has a smaller size when compared to red thrombus, and is associated with high fibrin infiltration, shorter ischemic times and lower mortality^[31]. Red thrombi are wet, gelatinous and resemble a blood clot being formed by fibrin, erythrocytes and platelets^[30], causing complete occlusion of the vessel^[18].

Thrombi can also be classified according to its age: (1) recent (newly formed), composed primarily of fibrin, white blood cells and red blood cells (Figure 1); (2) lytic (intermediate), characterized by the presence of apoptosis of leukocytes (Figure 2); and (3) organized thrombi, classified mainly by presenting collagen and connective soft tissue^[14,17].

Rittersma *et al*^[14] assessed coronary thrombi age in 199 STEMI patients submitted to AT within 6 h after onset of chest pain. The authors found that in at least 50% of patients, coronary thrombi were days or weeks old, indicating a variable period of plaque instability and thrombus formation initiated before onset of symptoms. These findings were later confirmed by another report by Kramer *et al*^[26]. In an important study with more than 1300 STEMI patients, fresh thrombus was identified in approximately 30% of the patients. The mortality rates at the 4-year follow-up were significantly higher in patients with older thrombi (16%) when compared to those with fresh thrombus (7%)^[32].

Silvain *et al*^{(15]} used magnetic resonance imaging to evaluate the composition of coronary thrombus and its association with ischemic time. It was found that fibrin content increased with ischemic time, ranging from 48% (< 3 h) up to 67% (> 6 h), whereas platelet content decreased from 21% (< 3 h) to 9% (> 6 h). Multivariate analysis indicated that ischemic time was the only predictor of thrombus composition, with a 2-fold increase of fibrin content per ischemic hour^[15].

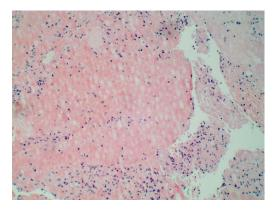

Figure 2 Coronary thrombus with lysis focuses in few neutrophils, hematoxylin-eosin, 200 \times .

Immunohistochemical analysis

Immunohistochemistry detects surface proteins in the cells of tissues using the principle of antibodies binding specifically to antigens. It is used in specimens removed surgically or in autopsies. In the assessment of thrombi retrieved by AT, this can also be an additional tool to histopathology, in order to increase the sensitivity for recognition of thrombus components^[33,34].

Ikuta *et al*^[35] compared thrombotic material from individuals with stable or unstable angina with immunohistochemistry analysis. The patients with unstable coronary syndromes presented higher platelet aggregation and activation, and also increased immunoreactivity of GP II b/III a and P-selectin^[35].

Iwata *et al*^[36] analysed the cellular constituents of 108 thrombi aspirated from coronary lesions in 62 patients who underwent emergent intervention for the treatment of acute (< 24 h) or recent (24-72 h) STEMIs. The content of platelets, as determined by immunostaining for CD42a, presented a negative correlation with the time since the onset of chest pain. The ratio of CD34-positive cells in intracoronary thrombi had a significant positive correlation with restenosis at follow-up coronary angiography. This finding indicates that the early accumulation of primitive cells in platelet aggregates may play a role in neointimal growth after successful coronary intervention in patients with acute coronary syndromes.

Sambola *et al*⁽³⁷⁾ compared the content of thrombotic and fibrinolytic factors in thrombi of patients submitted to rescue PCI to those with successful thrombolysis. Thrombi resistant to lysis showed higher content of platelets, fibrin, P-selectin and Von Willebrand Factor, demonstrating a disturbance in thrombus structure of these patients.

Yamashita *et al*^{(38]} examined thrombi removed within 24 h of acute MI with immunohistochemistry techniques, focusing on possible mechanisms of thrombosis in patients with DM. There was a paucity of CD34-positive cells in the specimens analyzed, suggesting that the ability of these cells to down-regulate thrombus formation and facilitate thrombus organization was

Table 1 Studies evaluating aspirated thrombus characteristics of ST-elevation acu	te myocardial infarction patients
---	-----------------------------------

Ref.	Main comparison/subject	n	Results
Quadros et al ^[31]	White vs red thrombus	113	Mortality (0% <i>vs</i> 10.1%; <i>P</i> = 0.05), size (0.4 ± 0.2 <i>vs</i> 0.6 ± 0.4 mm, <i>P</i> < 0.001), fibrin (68%
			$\pm 19\%$ vs 44% $\pm 18\%$, P < 0.001), ischemic time (4.5 ± 2.3 h vs 6.1 ± 3.1 h, P = 0.01)
Rittersma et al ^[14]	Age of intracoronary thrombi	199	Organized: 9%, lytic changes: 35%, fresh: 49%, both fresh and organized: 7%
Kramer et al ^[26]	Older vs fresh thrombus	1315	All-cause mortality at 4 yr (16.2% vs 7.4%, hazard ratio: 1.82, 95% CI: 1.17-2.85,
			P = 0.008)
Silvain et al ^[15]	Composition of coronary	45	Fibrin content: $48.4\% \pm 21\%$ (< 3 h) up to $66.9\% \pm 9\%$ (> 6 h) (<i>P</i> = 0.02)
	thrombus and its association		
	with ischemic time		
Iwata et al ^[36]	Restenosis vs without	108	CD34-positive primitive cells ($5.10\% \pm 0.66\%$ vs $1.88\% \pm 0.24\%$, $P < 0.01$)
	Restenosis		
Sambola et al ^[37]	Thrombus resistant to	20	Rescue PCI: Significantly higher levels of fibrin ($P = 0.016$), P-selectin ($P = 0.03$) and
	fibrinolysis vs sensible to lysis		VWF ($P = 0.03$) than patients who were underwent to primary PCI
Yamashita et al ^[38]	Thrombosis in diabetics vs non	50	Paucity of CD34-positive cells and higher expression of HMGB-1 in diabetics
	diabetics		

PCI: Percutaneous coronary intervention; VWF: Von willebrand factor; HMGB-1: High-mobility group box-1.

compromised in diabetic patients. On the other hand, the higher expression of HMGB-1 found in those with DM, in association with the thrombin-induced microvascular thrombosis accelerated by HMGB-1, may contribute to the adverse events frequently seen in these patients^[38].

FUTURE PERSPECTIVES

In the previous sections of this paper, we have described several studies that aimed to investigate the physiopathology of human coronary thrombosis by studying specimens of thrombi retrieved by AT (Table 1). The majority of those studies used techniques such as traditional morphological evaluation, optical microscopy, scanning electron microscopy, magnetic resonance imaging, and immunohistochemistry. More recently, novel approaches have been described.

Ramaiola *et al*^[39] applied principles of proteomics and advanced cellular microscopy to evaluate retrieved coronary thrombi. The authors showed that profilin-1 (Pfn-1) levels in the systemic circulation are directly correlated to the duration of coronary artery thrombotic occlusion. Thrombus age is an independent predictor of long-term mortality^[32], and these results may suggest that measuring Pfn-1 levels could be used to assess ongoing thrombosis and occlusion time in clinical practice^[39].

The immune response mediated by lymphocytes is involved in the pathogenesis of the acute coronary syndromes^[3], but there is few evidence of the role of T cells in thrombus composition. Regulatory T cells (Treg) are an inherent anti-inflammatory component of adaptive immunity which exerts atheroprotective effects^[40-44]. Treg were frequently identified among T cell subsets present in coronary thrombi of patients presenting with ACS^[45], which raises the hypothesis of a local compensatory mechanism to attenuate inflammation^[46]. The concept of expanding antigen-specific Treg to diminish vascular inflammation and atherothrombosis by immunotherapy is appealing and may represent a new line of investigation^[45].

CONCLUSION

Thrombosis plays a central role in acute coronary syndromes. A better understanding of the human coronary thrombosis process *in vivo* and its relationship with clinical outcomes could be obtained by analyzes of specimens obtained by AT. Recent data signaling to new therapeutic targets has been recently provided, and insights from this line of investigation will help to further improve management of acute coronary disease.

REFERENCES

- Jernberg T, Johanson P, Held C, Svennblad B, Lindbäck J, Wallentin L. Association between adoption of evidence-based treatment and survival for patients with ST-elevation myocardial infarction. *JAMA* 2011; 305: 1677-1684 [PMID: 21521849 DOI: 10.1001/jama.2011.522]
- 2 WHO Fact sheet N° 310. [updated 2014 May]. Available from: URL: http://www.who.int/mediacentre/factsheets/fs310/en/
- 3 **Libby P**. Mechanisms of acute coronary syndromes and their implications for therapy. *N Engl J Med* 2013; **368**: 2004-2013 [PMID: 23697515 DOI: 10.1056/NEJMra1216063]
- 4 Wallentin L, Becker RC, Budaj A, Cannon CP, Emanuelsson H, Held C, Horrow J, Husted S, James S, Katus H, Mahaffey KW, Scirica BM, Skene A, Steg PG, Storey RF, Harrington RA, Freij A, Thorsén M. Ticagrelor versus clopidogrel in patients with acute coronary syndromes. *N Engl J Med* 2009; **361**: 1045-1057 [PMID: 19717846 DOI: 10.1056/NEJMoa0904327]
- 5 Wiviott SD, Braunwald E, McCabe CH, Montalescot G, Ruzyllo W, Gottlieb S, Neumann FJ, Ardissino D, De Servi S, Murphy SA, Riesmeyer J, Weerakkody G, Gibson CM, Antman EM. Prasugrel versus clopidogrel in patients with acute coronary syndromes. *N Engl J Med* 2007; 357: 2001-2015 [PMID: 17982182 DOI: 10.1056/ NEJMoa0706482]
- 6 Bonaca MP, Bhatt DL, Cohen M, Steg PG, Storey RF, Jensen EC, Magnani G, Bansilal S, Fish MP, Im K, Bengtsson O, Oude Ophuis T, Budaj A, Theroux P, Ruda M, Hamm C, Goto S, Spinar J, Nicolau JC, Kiss RG, Murphy SA, Wiviott SD, Held P, Braunwald E, Sabatine MS. Long-term use of ticagrelor in patients with prior myocardial infarction. *N Engl J Med* 2015; **372**: 1791-1800 [PMID: 25773268 DOI: 10.1056/NEJMoa1500857]
- 7 Keeley EC, Boura JA, Grines CL. Primary angioplasty versus intravenous thrombolytic therapy for acute myocardial infarction: a quantitative review of 23 randomised trials. *Lancet* 2003; **361**: 13-20 [PMID: 12517460]
- 8 **Svilaas T**, Vlaar PJ, van der Horst IC, Diercks GF, de Smet BJ, van den Heuvel AF, Anthonio RL, Jessurun GA, Tan ES, Suurmeijer



Ribeiro DRP et al. Physiopathology of human coronary thrombosis

AJ, Zijlstra F. Thrombus aspiration during primary percutaneous coronary intervention. *N Engl J Med* 2008; **358**: 557-567 [PMID: 18256391 DOI: 10.1056/NEJMoa0706416]

- 9 Jolly SS, Cairns JA, Yusuf S, Meeks B, Pogue J, Rokoss MJ, Kedev S, Thabane L, Stankovic G, Moreno R, Gershlick A, Chowdhary S, Lavi S, Niemelä K, Steg PG, Bernat I, Xu Y, Cantor WJ, Overgaard CB, Naber CK, Cheema AN, Welsh RC, Bertrand OF, Avezum A, Bhindi R, Pancholy S, Rao SV, Natarajan MK, ten Berg JM, Shestakovska O, Gao P, Widimsky P, Džavík V. Randomized trial of primary PCI with or without routine manual thrombectomy. *N Engl J Med* 2015; **372**: 1389-1398 [PMID: 25853743 DOI: 10.1056/ NEJMoa1415098]
- 10 Fröbert O, Lagerqvist B, Olivecrona GK, Omerovic E, Gudnason T, Maeng M, Aasa M, Angerås O, Calais F, Danielewicz M, Erlinge D, Hellsten L, Jensen U, Johansson AC, Kåregren A, Nilsson J, Robertson L, Sandhall L, Sjögren I, Ostlund O, Harnek J, James SK. Thrombus aspiration during ST-segment elevation myocardial infarction. *N Engl J Med* 2013; **369**: 1587-1597 [PMID: 23991656 DOI: 10.1056/NEJMoa1308789]
- 11 Lagerqvist B, Fröbert O, Olivecrona GK, Gudnason T, Maeng M, Alström P, Andersson J, Calais F, Carlsson J, Collste O, Götberg M, Hårdhammar P, Ioanes D, Kallryd A, Linder R, Lundin A, Odenstedt J, Omerovic E, Puskar V, Tödt T, Zelleroth E, Östlund O, James SK. Outcomes 1 year after thrombus aspiration for myocardial infarction. *N Engl J Med* 2014; **371**: 1111-1120 [PMID: 25176395 DOI: 10.1056/NEJMoa1405707]
- 12 Bhindi R, Kajander OA, Jolly SS, Kassam S, Lavi S, Niemelä K, Fung A, Cheema AN, Meeks B, Alexopoulos D, Kočka V, Cantor WJ, Kaivosoja TP, Shestakovska O, Gao P, Stankovic G, Džavík V, Sheth T. Culprit lesion thrombus burden after manual thrombectomy or percutaneous coronary intervention-alone in ST-segment elevation myocardial infarction: the optical coherence tomography sub-study of the TOTAL (ThrOmbecTomy versus PCI ALone) trial. *Eur Heart* J 2015; 36: 1892-1900 [PMID: 25994742 DOI: 10.1093/eurheartj/ ehv176]
- 13 **Overgaard CB**. Angiographic Sub-study of the TOTAL trial: a randomized trial of manual thrombectomy during PCI for STEMI. Paper presented at: EuroPCR; 2015 May 20-23; Paris, France
- 14 Rittersma SZ, van der Wal AC, Koch KT, Piek JJ, Henriques JP, Mulder KJ, Ploegmakers JP, Meesterman M, de Winter RJ. Plaque instability frequently occurs days or weeks before occlusive coronary thrombosis: a pathological thrombectomy study in primary percutaneous coronary intervention. *Circulation* 2005; 111: 1160-1165 [PMID: 15723983 DOI: 10.1161/01. CIR.0000157141.00778.AC]
- 15 Silvain J, Collet JP, Nagaswami C, Beygui F, Edmondson KE, Bellemain-Appaix A, Cayla G, Pena A, Brugier D, Barthelemy O, Montalescot G, Weisel JW. Composition of coronary thrombus in acute myocardial infarction. *J Am Coll Cardiol* 2011; **57**: 1359-1367 [PMID: 21414532 DOI: 10.1016/j.jacc.2010.09.077]
- 16 Burke AP, Kolodgie FD, Farb A, Weber DK, Malcom GT, Smialek J, Virmani R. Healed plaque ruptures and sudden coronary death: evidence that subclinical rupture has a role in plaque progression. *Circulation* 2001; 103: 934-940 [PMID: 11181466 DOI: 10.1161/01. CIR.103.7.934]
- 17 Henriques de Gouveia R, van der Wal AC, van der Loos CM, Becker AE. Sudden unexpected death in young adults. Discrepancies between initiation of acute plaque complications and the onset of acute coronary death. *Eur Heart J* 2002; 23: 1433-1440 [PMID: 12208223 DOI: 10.1053/euhj.2002.3159]
- 18 Mizuno K, Satomura K, Miyamoto A, Arakawa K, Shibuya T, Arai T, Kurita A, Nakamura H, Ambrose JA. Angioscopic evaluation of coronary-artery thrombi in acute coronary syndromes. *N Engl J Med* 1992; **326**: 287-291 [PMID: 1728732 DOI: 10.1056/ NEJM199201303260502]
- 19 Abela GS, Eisenberg JD, Mittleman MA, Nesto RW, Leeman D, Zarich S, Waxman S, Prieto AR, Manzo KS. Detecting and differentiating white from red coronary thrombus by angiography in angina pectoris and in acute myocardial infarction. *Am J Cardiol* 1999; 83: 94-97, A8 [PMID: 10073790]

- 20 Uchida Y, Masuo M, Tomaru T, Kato A, Sugimoto T. Fiberoptic observation of thrombosis and thrombolysis in isolated human coronary arteries. *Am Heart J* 1986; **112**: 691-696 [PMID: 3766368 DOI: 10.1016/0002-8703(86)90462-X]
- 21 Viswanathan GN, Marshall SM, Schechter CB, Balasubramaniam K, Badimon JJ, Zaman AG. Thrombus and antiplatelet therapy in type 2 diabetes mellitus. A prospective study after non-ST elevation acute coronary syndrome and a randomised, blinded, placebo-controlled study in stable angina. *Thromb Haemost* 2012; 108: 937-945 [PMID: 23015113 DOI: 10.1160/TH12-06-0408]
- 22 Vink MA, Kramer MC, Li X, Damman P, Rittersma SZ, Koch KT, van der Wal AC, Tijssen JG, de Winter RJ. Clinical and angiographic predictors and prognostic value of failed thrombus aspiration in primary percutaneous coronary intervention. *JACC Cardiovasc Interv* 2011; 4: 634-642 [PMID: 21700249 DOI: 10.1016/j.jcin.2011.03.009]
- 23 Hemodynamic Disorders, Thromboembolic Disease and Shock. In: Kumar V, Abbas AK, Aster JC. Robbins and Cotran Pathologic Basis of Disease, Professional Edition. 9th ed. Philadelphia: Elsevier Saunders, 2015: 113-135
- 24 Niccoli G, Spaziani C, Marino M, Pontecorvo ML, Cosentino N, Bacà M, Porto I, Leone AM, Crea F. Effect of chronic Aspirin therapy on angiographic thrombotic burden in patients admitted for a first ST-elevation myocardial infarction. *Am J Cardiol* 2010; 105: 587-591 [PMID: 20185001 DOI: 10.1016/j.amjcard.2009.10.040]
- 25 Goto S. Propagation of arterial thrombi: local and remote contributory factors. *Arterioscler Thromb Vasc Biol* 2004; 24: 2207-2208 [PMID: 15576643 DOI: 10.1161/01.ATV.0000149144.86 175.03]
- 26 Kramer MC, van der Wal AC, Koch KT, Rittersma SZ, Li X, Ploegmakers HP, Henriques JP, van der Schaaf RJ, Baan J, Vis MM, Meesterman MG, Piek JJ, Tijssen JG, de Winter RJ. Histopathological features of aspirated thrombi after primary percutaneous coronary intervention in patients with ST-elevation myocardial infarction. *PLoS One* 2009; 4: e5817 [PMID: 19503788 DOI: 10.1371/journal.pone.0005817]
- 27 Mabin TA, Holmes DR, Smith HC, Vlietstra RE, Bove AA, Reeder GS, Chesebro JH, Bresnahan JF, Orszulak TA. Intracoronary thrombus: role in coronary occlusion complicating percutaneous transluminal coronary angioplasty. *J Am Coll Cardiol* 1985; 5: 198-202 [PMID: 3155759 DOI: 10.1016/S0735-1097(85)80037-1]
- 28 Sianos G, Papafaklis MI, Daemen J, Vaina S, van Mieghem CA, van Domburg RT, Michalis LK, Serruys PW. Angiographic stent thrombosis after routine use of drug-eluting stents in ST-segment elevation myocardial infarction: the importance of thrombus burden. *J Am Coll Cardiol* 2007; **50**: 573-583 [PMID: 17692740 DOI: 10.1016/j.jacc.2007.04.059]
- 29 Moreno PR, Murcia AM, Palacios IF, Leon MN, Bernardi VH, Fuster V, Fallon JT. Coronary composition and macrophage infiltration in atherectomy specimens from patients with diabetes mellitus. *Circulation* 2000; 102: 2180-2184 [PMID: 11056089 DOI: 10.1161/01.CIR.102.18.2180]
- 30 Pasternack RC, Braunwald E, Sobel BE. Acute myocardial infarction. In: Braunwald E. Heart Disease: a Textbook of Cardiovascular Medicine, Vol 2. 3rd ed. Philadelphia: W.B. Saunders, 1988: 1222-313
- 31 Quadros AS, Cambruzzi E, Sebben J, David RB, Abelin A, Welter D, Sarmento-Leite R, Mehta RH, Gottschall CA, Lopes RD. Red versus white thrombi in patients with ST-elevation myocardial infarction undergoing primary percutaneous coronary intervention: clinical and angiographic outcomes. *Am Heart J* 2012; **164**: 553-560 [PMID: 23067914 DOI: 10.1016/j.ahj.2012.07.022]
- 32 **Kramer MC**, van der Wal AC, Koch KT, Ploegmakers JP, van der Schaaf RJ, Henriques JP, Baan J, Rittersma SZ, Vis MM, Piek JJ, Tijssen JG, de Winter RJ. Presence of older thrombus is an independent predictor of long-term mortality in patients with ST-elevation myocardial infarction treated with thrombus aspiration during primary percutaneous coronary intervention. *Circulation* 2008; **118**: 1810-1816 [PMID: 18852369 DOI: 10.1161/ CIRCULATIONAHA.108.780734]

Ribeiro DRP et al. Physiopathology of human coronary thrombosis

- 33 Arbustini E, Dal Bello B, Morbini P, Gavazzi A, Specchia G, Viganò M. Immunohistochemical characterization of coronary thrombi in allograft vascular disease. *Transplantation* 2000; 69: 1095-1101 [PMID: 10762213 DOI: 10.1097/00007890-200003270-00013]
- 34 Fukuchi M, Watanabe J, Kumagai K, Katori Y, Baba S, Fukuda K, Yagi T, Iguchi A, Yokoyama H, Miura M, Kagaya Y, Sato S, Tabayashi K, Shirato K. Increased von Willebrand factor in the endocardium as a local predisposing factor for thrombogenesis in overloaded human atrial appendage. *J Am Coll Cardiol* 2001; 37: 1436-1442 [PMID: 11300458 DOI: 10.1016/ S0735-1097(01)01125-1]
- 35 Ikuta T, Naruko T, Ikura Y, Ohsawa M, Fukushima H, Shirai N, Itoh A, Haze K, Ehara S, Sasaki Y, Shibata T, Suehiro S, Ueda M. Immunolocalization of platelet glycoprotein IIb/IIIa and P-selectin, and neutrophil-platelet interaction in human coronary unstable plaques. *Int J Mol Med* 2005; 15: 573-577 [PMID: 15754016 DOI: 10.3892/ijmm.15.4.573]
- 36 Iwata H, Sata M, Ando J, Fujita H, Morita T, Sawaki D, Takahashi M, Hirata Y, Takanashi S, Tabata M, Hirata Y, Nagai R. Impact of primitive cells in intracoronary thrombi on lesion prognosis: temporal analysis of cellular constituents of thrombotic material obtained from patients with acute coronary syndrome. *Heart* 2010; 96: 748-755 [PMID: 20448125 DOI: 10.1136/hrt.2009.181040]
- 37 Sambola A, Francisco J, Del Blanco BG, Ruiz-Meana M, Martí G, Otaegui I, Serra V, Barrabes JA, Figueras J, García-Dorado D. Immunohistochemical and molecular characteristics of coronary thrombus resistant to fibrinolysis. *J Am Coll Cardiol* 2012; 59: E448-E448 [DOI: 10.1016/S0735-1097(12)60449-5]
- 38 Yamashita A, Nishihira K, Matsuura Y, Ito T, Kawahara K, Hatakeyama K, Hashiguchi T, Maruyama I, Yagi H, Matsumoto M, Fujimura Y, Kitamura K, Shibata Y, Asada Y. Paucity of CD34positive cells and increased expression of high-mobility group box 1 in coronary thrombus with type 2 diabetes mellitus. *Atherosclerosis* 2012; 224: 511-514 [PMID: 22862965 DOI: 10.1016/j.atheroscleros is.2012.07.027]

- 39 Ramaiola I, Padró T, Peña E, Juan-Babot O, Cubedo J, Martin-Yuste V, Sabate M, Badimon L. Changes in thrombus composition and profilin-1 release in acute myocardial infarction. *Eur Heart J* 2015; 36: 965-975 [PMID: 25217443 DOI: 10.1093/eurheartj/ehu356]
- 40 Weber C, Noels H. Atherosclerosis: current pathogenesis and therapeutic options. *Nat Med* 2011; **17**: 1410-1422 [PMID: 22064431 DOI: 10.1038/nm.2538]
- 41 Björkbacka H, Fredrikson GN, Nilsson J. Emerging biomarkers and intervention targets for immune-modulation of atherosclerosis - a review of the experimental evidence. *Atherosclerosis* 2013; 227: 9-17 [PMID: 23177975 DOI: 10.1016/j.atherosclerosis.2012.10.074]
- 42 Klingenberg R, Hansson GK. Treating inflammation in atherosclerotic cardiovascular disease: emerging therapies. *Eur Heart J* 2009; 30: 2838-2844 [PMID: 19880848 DOI: 10.1093/ eurheartj/ehp477]
- 43 Lahoute C, Herbin O, Mallat Z, Tedgui A. Adaptive immunity in atherosclerosis: mechanisms and future therapeutic targets. *Nat Rev Cardiol* 2011; 8: 348-358 [PMID: 21502963 DOI: 10.1038/ nrcardio.2011.62]
- 44 Ait-Oufella H, Salomon BL, Potteaux S, Robertson AK, Gourdy P, Zoll J, Merval R, Esposito B, Cohen JL, Fisson S, Flavell RA, Hansson GK, Klatzmann D, Tedgui A, Mallat Z. Natural regulatory T cells control the development of atherosclerosis in mice. *Nat Med* 2006; 12: 178-180 [PMID: 16462800]
- 45 Klingenberg R, Brokopp CE, Grivès A, Courtier A, Jaguszewski M, Pasqual N, Vlaskou Badra E, Lewandowski A, Gaemperli O, Hoerstrup SP, Maier W, Landmesser U, Lüscher TF, Matter CM. Clonal restriction and predominance of regulatory T cells in coronary thrombi of patients with acute coronary syndromes. *Eur Heart J* 2015; 36: 1041-1048 [PMID: 24419807]
- 46 Wyss CA, Neidhart M, Altwegg L, Spanaus KS, Yonekawa K, Wischnewsky MB, Corti R, Kucher N, Roffi M, Eberli FR, Amann-Vesti B, Gay S, von Eckardstein A, Lüscher TF, Maier W. Cellular actors, Toll-like receptors, and local cytokine profile in acute coronary syndromes. *Eur Heart J* 2010; **31**: 1457-1469 [PMID: 20447947 DOI: 10.1093/eurheartj/ehq084]

P- Reviewer: Lazzeri C, Landesberg G S- Editor: Kong JX L- Editor: A E- Editor: Jiao XK







Published by Baishideng Publishing Group Inc

8226 Regency Drive, Pleasanton, CA 94588, USA Telephone: +1-925-223-8242 Fax: +1-925-223-8243 E-mail: bpgoffice@wjgnet.com Help Desk: http://www.wjgnet.com/esps/helpdesk.aspx http://www.wjgnet.com

